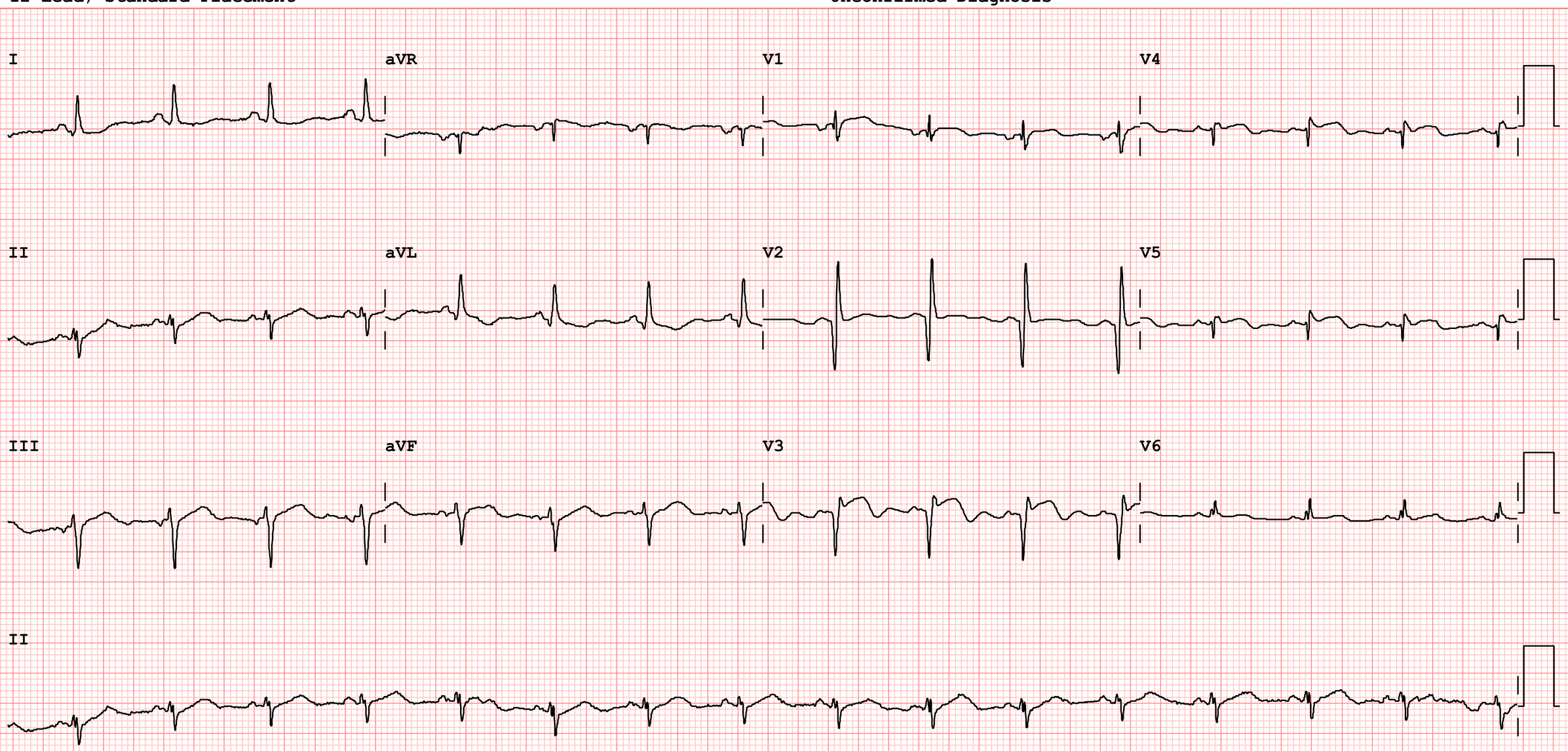
AMEDHABEE 10/08/2022 11:30:04

76 Years Female SRINIVASA HEART CENTRE,HNK,WGL.

Rate	96	. SINUS RHYTHM.....normal P axis, V-rate 50- 99
RR	625	. SHORT PR INTERVAL.....PR <110mS
PR	109	. PROBABLE LEFT ATRIAL ENLARGEMENT.....P >50mS, <-0.10mV V1
QRSD	84	. LEFT AXIS DEVIATION.....QRS axis (-30,-90)
QT	345	. ABNORMAL R-WAVE PROGRESSION, EARLY TRANSITION.....QRS area>0 in V2
QTcB	436	. CONSIDER ANTERIOR INFARCT.....Q >30mS in V2-V5
QTcF	404	. NONSPECIFIC T ABNORMALITIES, LATERAL LEADS.....T <-0.10mV, I aVL V5 V6
--AXIS--		. ST ELEVATION, CONSIDER INFERIOR INJURY.....ST >0.08mV, II III aVF
P	4	
QRS	-36	
T	95	

- ABNORMAL ECG -

12 Lead; Standard Placement Unconfirmed Diagnosis



Device: Speed: 25 mm/sec Limb: 10 mm/mV Chest: 10.0 mm/mV F 60~ 0.15-150 Hz 100B CL P?